



Histopathological Changes on Liver Architecture Due to Toxic Effect of Chromium with Protective Role of Vitamin E on Albino Rats: A Prospective Study

Hina Kausar¹ Alok Tripathi¹ Ram Kumar Kaushik¹ Satyam Khare¹ Shilpi Jain¹ Shobhit Raizaday¹

Int | Recent Surg Med Sci 2023;9:28-33.

Address for correspondence Hina Kausar, MD, Department of Anatomy, Subharti Medical College, Swami Vivekanand Subharti University, N.H.-58, Delhi-Haridwar Bypass Road, Meerut 250005, Uttar Pradesh, India (e-mail: tabish322@gmail.com).

Abstract

Introduction This histopathological study was done with an aim to learn about the biohazardous effects of chromium toxicity with protective role of alpha-tocopherol on liver parenchyma of albino rat when fed orally.

Materials and Methods The study was conducted in the Department of Anatomy at Subharti Medical College, Meerut (Uttar Pradesh), India, in collaboration with Department of Pathology and Pharmacology.

The experiment was conducted as per the quidelines of the Committee for Purpose of Control and Supervision of Experiments on Animals, with registration number 1204/PO/Re/S/2008/CPSEA, and with permission of the Animal Ethical Committee, on 36 adult male rats of \sim 60 days of age; 140 \pm 20 g of body weight was used; all the experimental animals were kept in polypropylene cage, and fed with pellet diet and water.

Keywords

- ► chromium
- ► vitamin E
- ► Kupffer cells
- periportal necrosis
- Z-proportion test

Result When exposed to chromium for long, it resulted in toxicity and damaged the cellular components during reduction process of chromium by releasing of free radicals, leading to deoxyribonucleic acid damage, but the chain-breaking antioxidant effects of alpha-tocopherol played an important role by reversing the damage caused by chromium toxicity, hence proved hepatoprotective.

Conclusion Vitamin E (alpha-tocopherol) is proved to be hepatoprotective against hepatotoxic effect of chromium metal.

Introduction

Liver is an organ for metabolism, detoxification, and secretory functions. It is open to hepatotoxicity through an oxidative stress mediated mechanism¹ where there is increase in hepato- malondialdehyde (MDA) and decrease in protective glutathione reductase (GSH) levels.²

Heavy metals like chromium when exposed to an organism (mammals) for long term result in slow progressive physical, muscular, neurological, and degenerative changes,³ along with the changes in blood composition as it is toxic and carcinogenic in nature. Chromium (Cr), a heavy metal with atomic number 24, is a hard, brittle, corrosive element with

article published online July 5, 2022

DOI https://doi.org/ 10.1055/s-0042-1743449. ISSN 2455-7420.

© 2022. Medical and Surgical Update Society. All rights reserved. This is an open access article published by Thieme under the terms of the Creative Commons Attribution-NonDerivative-NonCommercial-License, permitting copying and reproduction so long as the original work is given appropriate credit. Contents may not be used for commercial purposes, or adapted, remixed, transformed or built upon. (https://creativecommons.org/ licenses/by-nc-nd/4.0/)

Thieme Medical and Scientific Publishers Pvt. Ltd., A-12, 2nd Floor, Sector 2, Noida-201301 UP, India

¹ Department of Anatomy, Subharti Medical College, Swami Vivekanand Subharti University, Meerut, Uttar Pradesh, India

high melting point,⁴ and occurs in two valence states in nature: trivalent chromium, Cr(III), and hexavalent chromium, Cr (VI).

Cr(VI) compounds have been reported to be more toxic and more carcinogenic than Cr(III), because once Cr(VI) passes through the cell membrane, it reduces to its lower oxidation state and generates reactive oxygen species (ROS).⁵ ROS causes injury to proteins, lipids, and deoxyribonucleic acid, leading to cellular oxidative stress,⁶ which causes oxidative stress mechanism and damages the organ. Alpha-tocopherol (vitamin E), an antioxidant, has been reported by many studies to be protective against hepatotoxicity by reducing the levels of MDA and increasing the levels of GSH and hence reversing the damage caused by chromium toxicity.

Materials and Methods

Study Design

The analytical study was conducted on 36 adult albino rats of ${\sim}60\,$ days of age, having $140\pm20\,g$ of body weight, in the Department of Anatomy at Subharti Medical College, Meerut (Uttar Pradesh), India, with approval, and following the study protocol, of the Committee for Purpose of Control and Supervision of Experiments on Animals, registration number 1204/PO/Re/S/2008/CPSEA, and with permission of the Institutional Animal Ethics Committee (IAEC). The study was conducted to compare the hepatotoxic effects of chromium metal against hepatoprotective effects of alpha-tocopherol.

Study Setting

Cr is extracted from potassium dichromate (K2Cr2O7), which dissolves in distilled water to get stock solution of 10 mg/kg body weight. This is further diluted in normal saline to get the required dose.

Alpha-tocopherol (vitamin E) is used in concentration of 125 mg/kg body weight.

For the study, 36 male albino rats of \sim 60 days of age and $140 \pm 20\,g$ of body weight were used.

All the experimental animals were kept in polypropylene cage, and fed with pellet diet and water.

Method

Four sections were made among the experimental animals, comprising of nine experimental animals in each section.

- Section 1: Nine animals as Control Group, kept on pellet and water.
- 2. Section II: Nine experimental animals for studying chromium toxicity; fed on stock solution of potassium dichromate with measure of 10 mg/kg body weight.
- 3. Section III: Nine animals for studying the combined effect of chromium with alpha-tocopherol (vitamin E).
- 4. Section IV: Nine animals to study the effect of alphatocopherol (protective effect) given as 125 mg/kg body weight.

Sections II and III were further divided into subsections as a, b, and c:

- a: drug is given for 1 day.
- b: drug is given for 2 weeks (14 days).
- c: drug is given for 6 weeks (42 days).

Section I: Only distilled water is given. **Section II:**

- IIa: Acute; 10 mg/kg of potassium dichromate given orally as single dose.
- IIb: Subacute; 10 mg/kg of potassium dichromate dissolved in distilled water given for 2 weeks.
- IIc: Chronic group; where 10 mg/kg of potassium dichromate in distilled water given for 6 weeks.

Section III: Here, 10 mg/kg body weight of potassium dichromate along with 125 mg/kg body weight of alphatocopherol given orally.

- IIIa: Acute; drugs given for 1 day.
- · IIIb: Chronic; drugs given for 6 weeks.

Section IV: Here, 125 mg/kg of alpha-tocopherol was given to the experimental animals for a period of 2 weeks by oral route.

Sacrificing of experimental animals was done within 24 hours of the last dose consumed, by stoking the dorsal aspect of the head. Animals were then dissected; livers were taken out and preserved in 10% buffered formalin. Sections were then prepared, stained with H&E stains, and mounted and observed for the histopathological changes such as lymphatic infiltration, vascular congestion, cloudy swelling, and periportal necrosis.

Sample Size

With permission of the IAEC, with registration number 1204/PO/Re/S/2008/CPSEA, 36 animals were selected for the study.

Statistical Analysis

After collecting the result and analysis performed throughout the research, the statistical analysis was performed using *Statistical Package for the Social Sciences* (SPSS) software, version 21, over 30 nonoverlapping fields per stained slides, and Z-proportion test was done for statistical significance, which was p < 0.05 (Table 1).

Result

Thirty nonoverlapping fields per stained slides were examined; SPSS 21 software version was used for statistical analysis and Z-proportion test was used for statistical significance, which was p < 0.05 (Table 1).

Section I (-Fig. 1): This is the control group that shows normal architecture of liver parenchyma. The lobes are separated by connective tissue septa, with portal triad and the central vein lined by endothelium.

Sinusoids separate hepatic plates; hepatocytes appear polyhedral with central rounded nucleus surrounded by basophilic granules.

Findings	Section II: Cr toxicity (%)	Section III: Cr + vitamin E (%)	Value difference	<i>p</i> -Value
Lymphatic infiltration	62.2	37.4	24.8	< 0.001
Vascular congestion	68.9	31.1	37.8	< 0.001
Kupffer cell proliferation	37.8	21.9	15.9	< 0.001
Cloudy swelling	61.1	11.1	50.0	< 0.001
Periportal necrosis	20.4	2.2	18.2	< 0.001

Table 1 Comparison by Z-proportion test of different histological components among the two sections

Note: p-Value < 0.001: significant.

Section II (~Fig. 2): This is the chromium toxicity group where potassium dichromate is given orally and has been assorted in subsections as follows:

- a: Acute; the subsection that received potassium dichromate for 1 day.
- b: Subacute; the subsection that received potassium dichromate for 14 days.
- c: Chronic; the subsection that received potassium dichromate for 42 days.

Subsections:

- Acute (a): with normal histological liver parenchyma; hepatic lobules are separated by connective tissue septa; portal triad and central vein are lined by endothelium; sinusoids separate the hepatic plates.
- Subacute (b): shows lymphatic infiltration and fatty changes with marginal cloudy swelling in liver parenchyma.
- Chronic (c): here there is presence of congested liver parenchyma with distorted endothelial lining of blood

vessels, dense lymphatic infiltration, and presence of numerous vacuoles showing fatty changes with eccentric nucleus. Kupffer cells proliferation and swelling of the cells are found due to cellular hypoxia, which damages the membrane pump leading to cloudy swelling. Also, distorted liver parenchyma due to inflammation extending up to the periportal region is seen causing dissolution of cell content leading to periportal necrosis.

Section III (~Fig. 3): This section shows chromium toxicity with protective effect of vitamin E; here liver parenchyma has almost reduced and reverses to almost histopathological architecture.

Section IV (**- Fig. 4**): This section shows protective effect of vitamin E; it shows normal histological pattern of liver parenchyma with hepatic plates separated by sinusoids; the portal triad and central veins are with normal endothelial lining. Lobules are separated by connective tissue septa; hepatocytes appear polyhedral with centrally placed nucleus surrounded by basophilic granules.

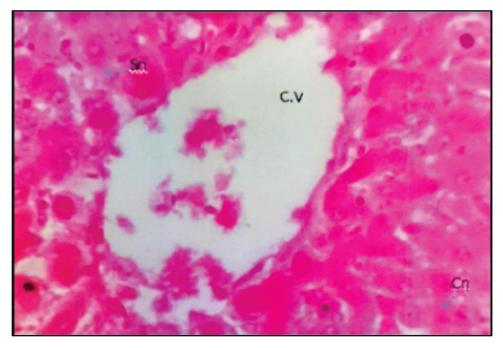

Fig. 1 The control group with normal architecture of liver parenchyma under ×400 (hematoxylin and eosin stain).

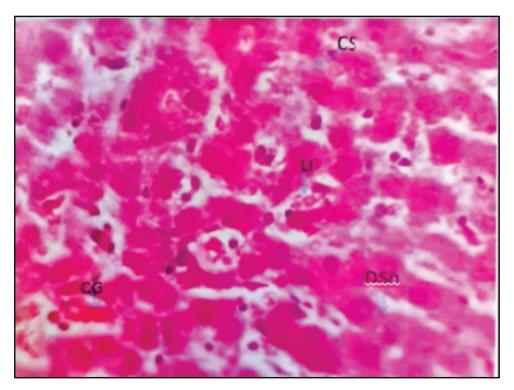

Fig. 2 Chromium(VI) toxicity with distorted liver parenchyma periportal necrosis under ×400 (hematoxylin and eosin stain).

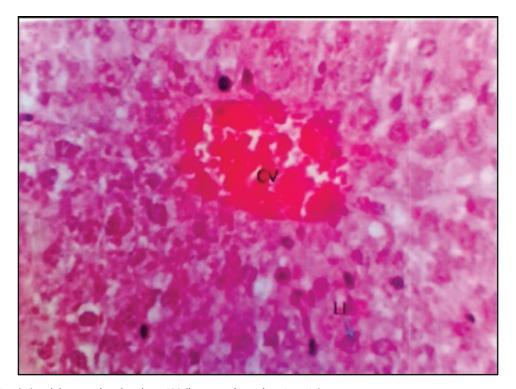

 $\textbf{Fig. 3} \quad \text{Chromium(VI)} + \text{alpha-tocopherol under} \times 400 \text{ (hematoxylin and eosin stain)}.$

Discussion

Chromium, an essential trace element, ⁷ is needed for various physiological carbohydrate metabolism in human.

The trace elements are needed for various physiological and biochemical actions such as transport across membrane,

conduction of nerves, contraction of muscles, and also in synthesis and stabilization of the nucleic acid and proteins.

Exposure to entry of chromium is via ingestion, inhalation, and skin absorption.

Depending upon the valence state, solubility in water, and transient time, the hexavalent chromium uptake is more

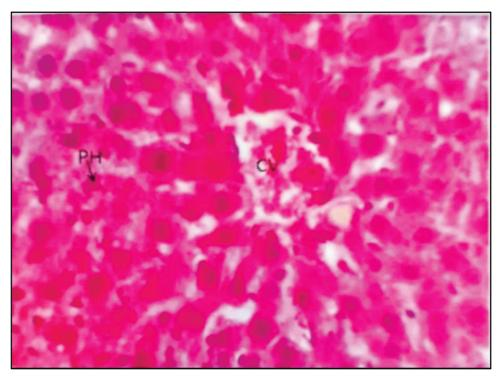

Fig. 4 Protective effect of alpha-tocopherol with normal histological pattern of liver parenchyma under ×400 (hematoxylin and eosin stain).

than the trivalent chromium and is taken up by erythrocytes more readily than trivalent chromium.

Dietary intake of chromium is between 40 and 220 $\mu g/24\,hours$. Chromium intake increases using stainless steel ware.

Overdose of chromium(VI), being highly toxic, is said to be carcinogenic.⁸

The toxicity of chromium(VI) plays an important role in penetrating all the body tissues and organs; hence, the palliative role of vitamin E on its toxicity.⁹

Previous studies of Acharya et al,¹⁰ Da Silva et al,¹¹ and Patolla and Barnes⁶ found distortion and damage of Kupffer cells, and cloudy swelling leading to necrotic changes.

Soudani et al¹² have shown that supplementation of antioxidant leads to reversal of the damaged hepatocytes to normal

Vitamin E, an antioxidant that eliminates lipid peroxyl and alkoxyl radicals, breaks the chain reaction of peroxidation of lipids, thus reversing altered histology.

Hence it is proved that vitamin E is hepatoprotective against metallic toxicity as an antioxidant enzyme. The study was similar to the study of Dwivedi and Jena. ¹³

In the study done, the toxic effect of chromium along with protective effect of vitamin E, when given together with chromium, was seen. Also, the damaging and distorting effect of chromium toxicity was reversed almost to the normal state, which related to the hepatocytic architecture.

Limitation of Study

None.

Human Subject

Not involved.

Animal Subject

Thirty-six albino rats were involved and sacrificed for the study with the permission of IAEC.

Conclusion

Toxic effect of chromium metal used in various industries such as steel, paints, or leather tanning is proven to be a health hazard.

Its exposure leads to various neurological, muscular, gastric, dermal, and hepatic deficiencies.

The chain-breaking antioxidant vitamin E plays an important role in reversing the damages caused by the chromium toxicity, hence proved hepatoprotective.

In the study done, protective effect of vitamin E, which feeds on free radicals, reverses the damages caused by the chromium(VI) toxicity, hence proved hepatoprotective.

Financial support and sponsorship None.

Conflict of Interest None.

Acknowledgments

The satisfaction that accompanies the successful completion of any task would be incomplete without the mention of people whose ceaseless cooperation made it possible, whose constant guidance and encouragement crown all efforts with success. I would like to thank Swami Vivekanand Subharti University, Meerut, Uttar Pradesh, India, for giving me the opportunity to undertake this research. I would like to thank my Head of the Department Dr. Satyam Khare, and Prof. Dr. Shilpi Jain, who is the biggest driving force behind my successful completion of the research. They have always been there to solve any query of mine and guided me in the right direction regarding the research. Without their help and inspiration, I would not have been able to complete the research. Also, I would like to thank my colleagues and family who guided me, helped me, and gave ideas and motivation at each step.

References

- 1 Susa N, Ueno S, Sugiyama M. Protective effect of vitamin-E on chromium (VI)-induced cytotoxicity and lipid peroxidation in primary culture of rat hepatocytes. Arch Toxicol 1996;71:20–24
- 2 O'Brien T, Xu J, Patierno SR. Effects of glutathione on chromiuminduced DNA crosslinking and DNA polymerase arrest. Mol Cell Biochem 2001;222(1-2):173–182
- 3 Wang XF, Xing ML, Shen Y, Zhu X, Xu LH. Oral administration of Cr (VI) induced oxidative stress, DNA damage and apoptotic cell death in mice. Toxicology 2006;288:16–23
- 4 Brandes EA, Greenaway HT, Stone HEN. Ductility in chromium. Nature 1956;178:587https://doi.org/10.1038/178587a0

- 5 Bagchi D, Bagchi M, Hassoun EA. Chromium induced excretion of urinary lipid metabolism DNA damage, generation of reactive oxygen species in Sprague-Dawley rats. Comp Biochem Physiol C Toxicol Pharmacol 1995;110:177–187
- 6 Patolla A, Barnes C. Oxidative stress, DNA damage induced by CrVI in Dawley rats. Toxicol. 2009;24:66–73
- 7 Gale TF. The embryotoxic response to maternal chromium trioxide exposure in different strains of hamsters. Environ Res 1982;29 (01):196–203
- 8 Anjum F, Shakoori AR. Sublethal effects of hexavalent chromium on the body growth rate and liver function enzymes of phenobarbitone-pretreated and promethazine-pretreated rabbits. J Environ Pathol Toxicol Oncol 1997;16(01):51–59
- 9 Costa M. Toxicity & carcinogenicity of hexavalent chromium in animal models & human. Crit Rev Toxicol 1997;27:431–442
- 10 Acharya S, Mehta K, Krishnan S, Rao CV. A subtoxic interactive toxicity study of ethanol and chromium in male Wistar rats. Alcohol 2001;23(02):99–108
- 11 Da Silva RF, Sala MA, De Souza AM. et al. Action of Cr III on rat liver structure, histometric & haematological studies. Int J Morphol 2006;24:197–203
- 12 Soudani N, Ben Amara I, Sefi M, Boudawara T, Zeghal N. Effects of selenium on chromium (VI)-induced hepatotoxicity in adult rats. Exp Toxicol Pathol 2011;63(06):541–548
- 13 Dwivedi DK, Jena GB. Glibenclamide protects against thioacetamide-induced hepatic damage in Wistar rat: investigation on NLRP3, MMP-2, and stellate cell activation. Naunyn Schmiedebergs Arch Pharmacol 2018;391(11):1257–1274